ANATOMIA DE LA FIGURA HUMANA

Altura



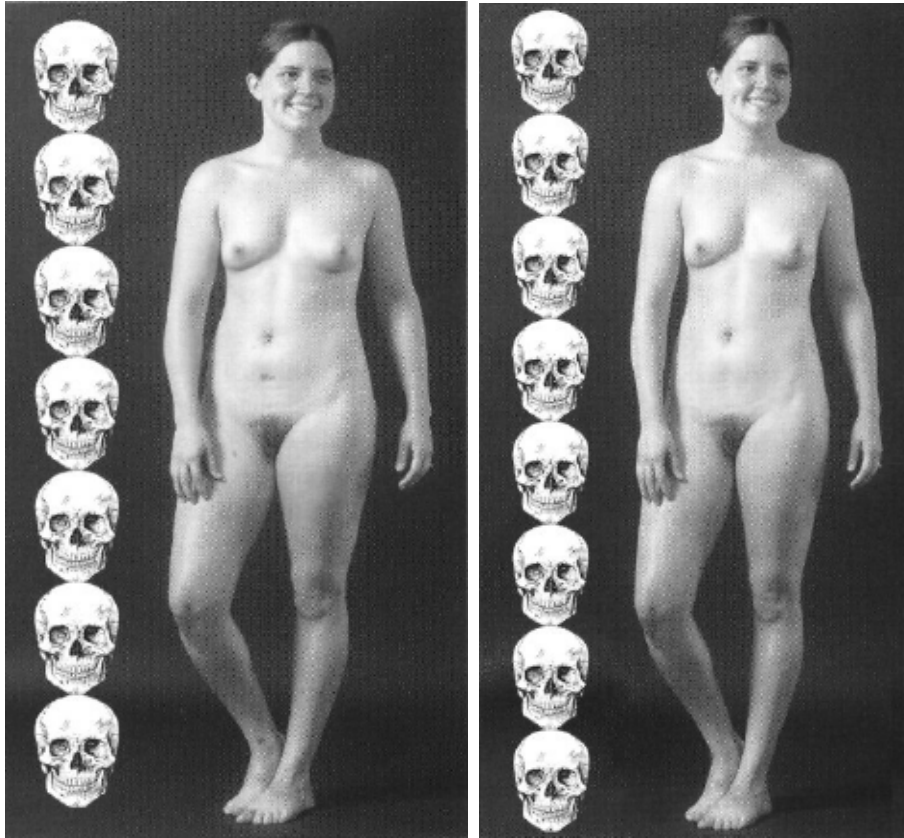

Torso



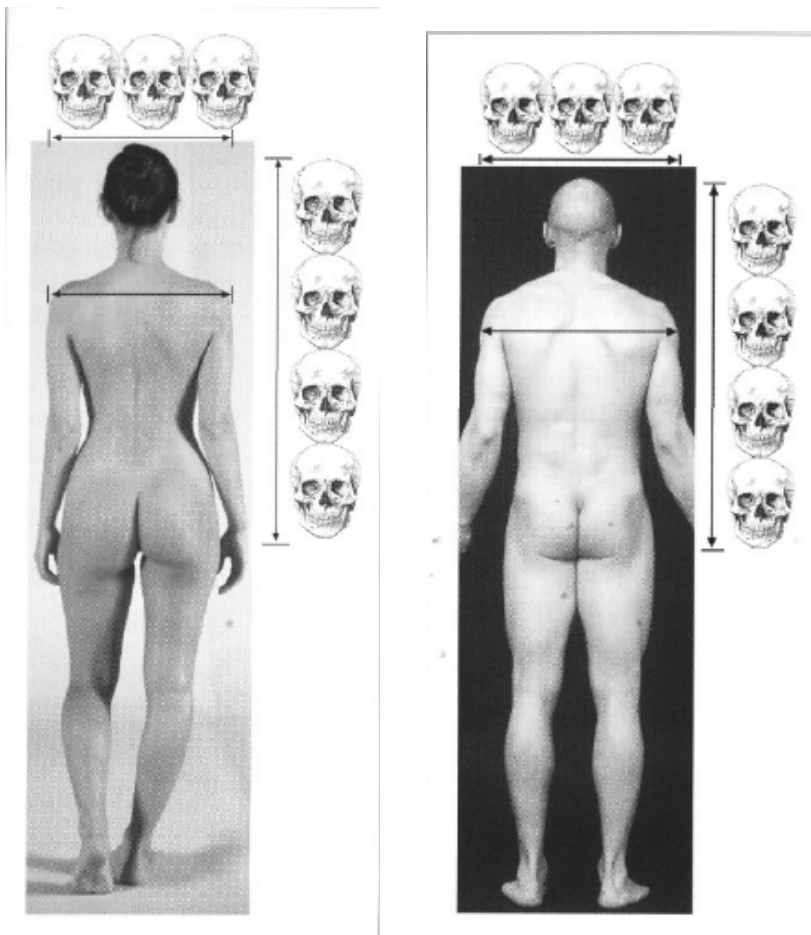

Esqueleto pronunciándose sobre la piel



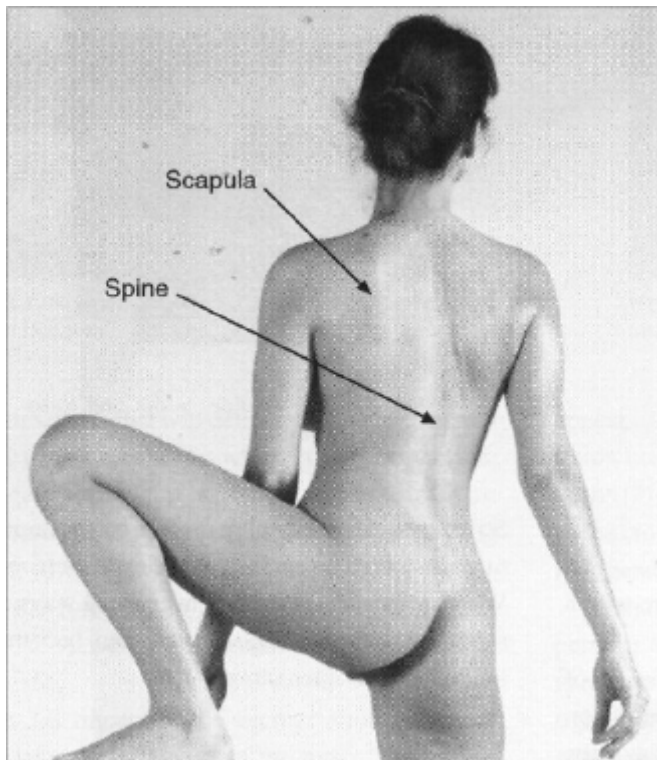

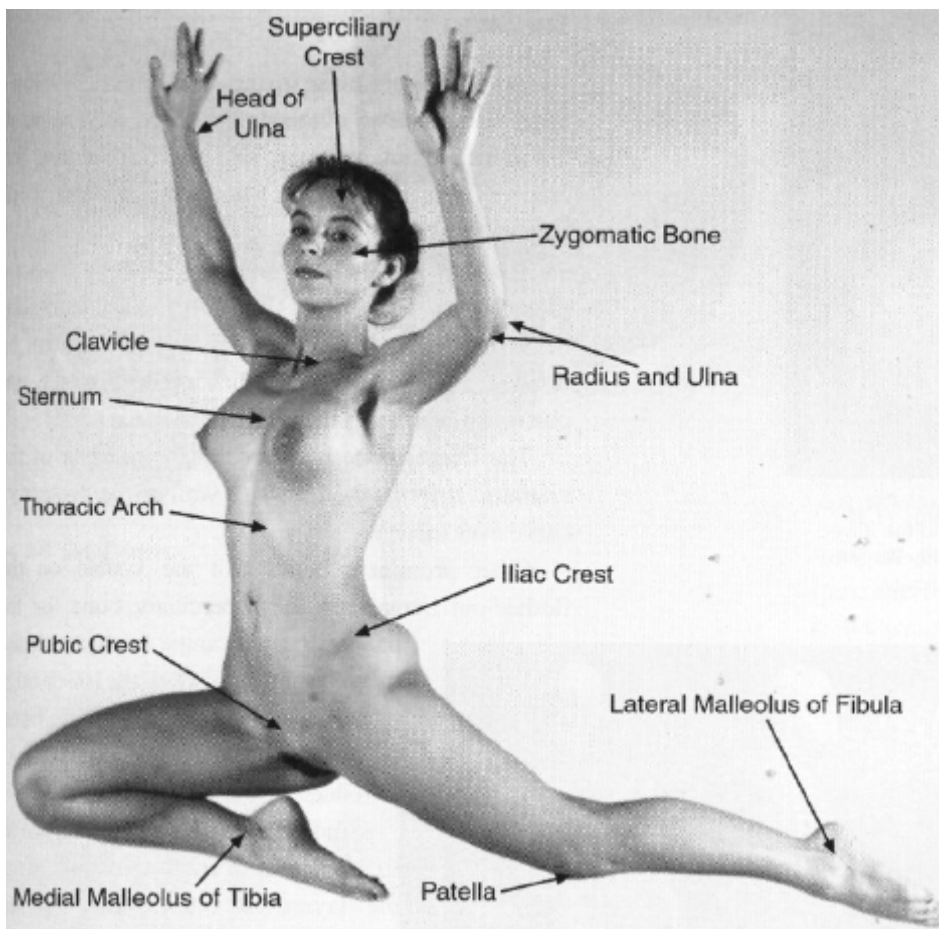

Esqueleto



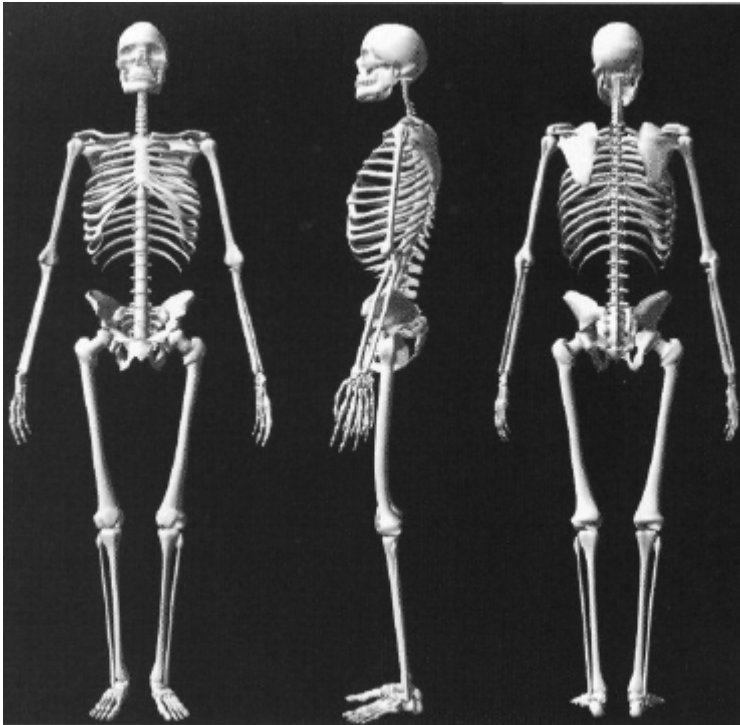

El craneo



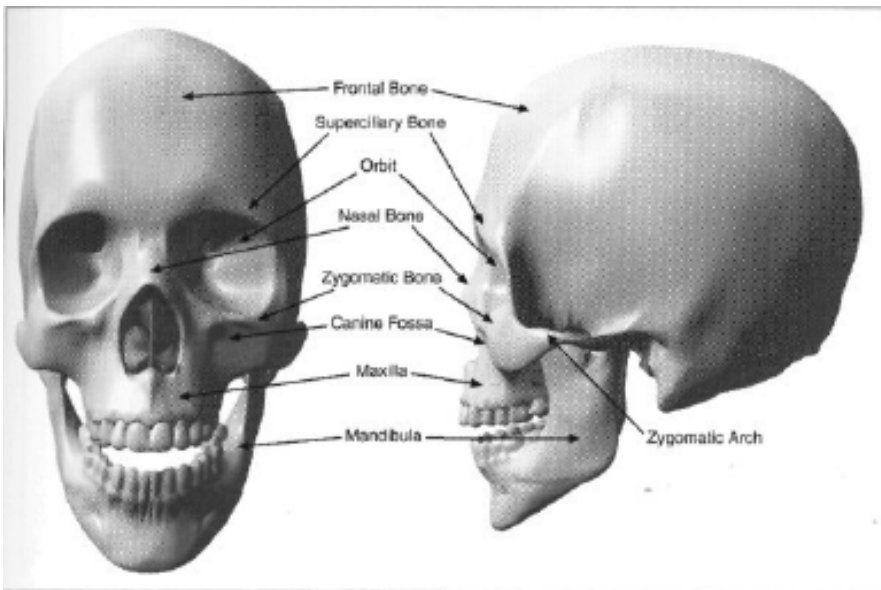

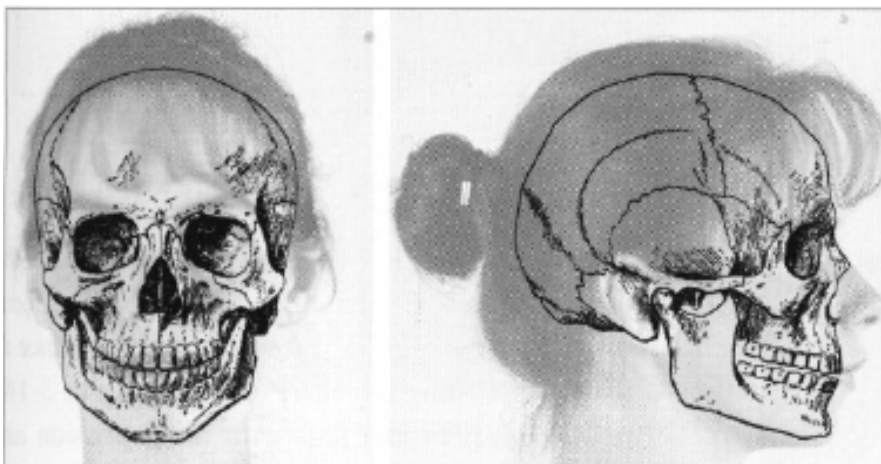

Esqueleto del Torso



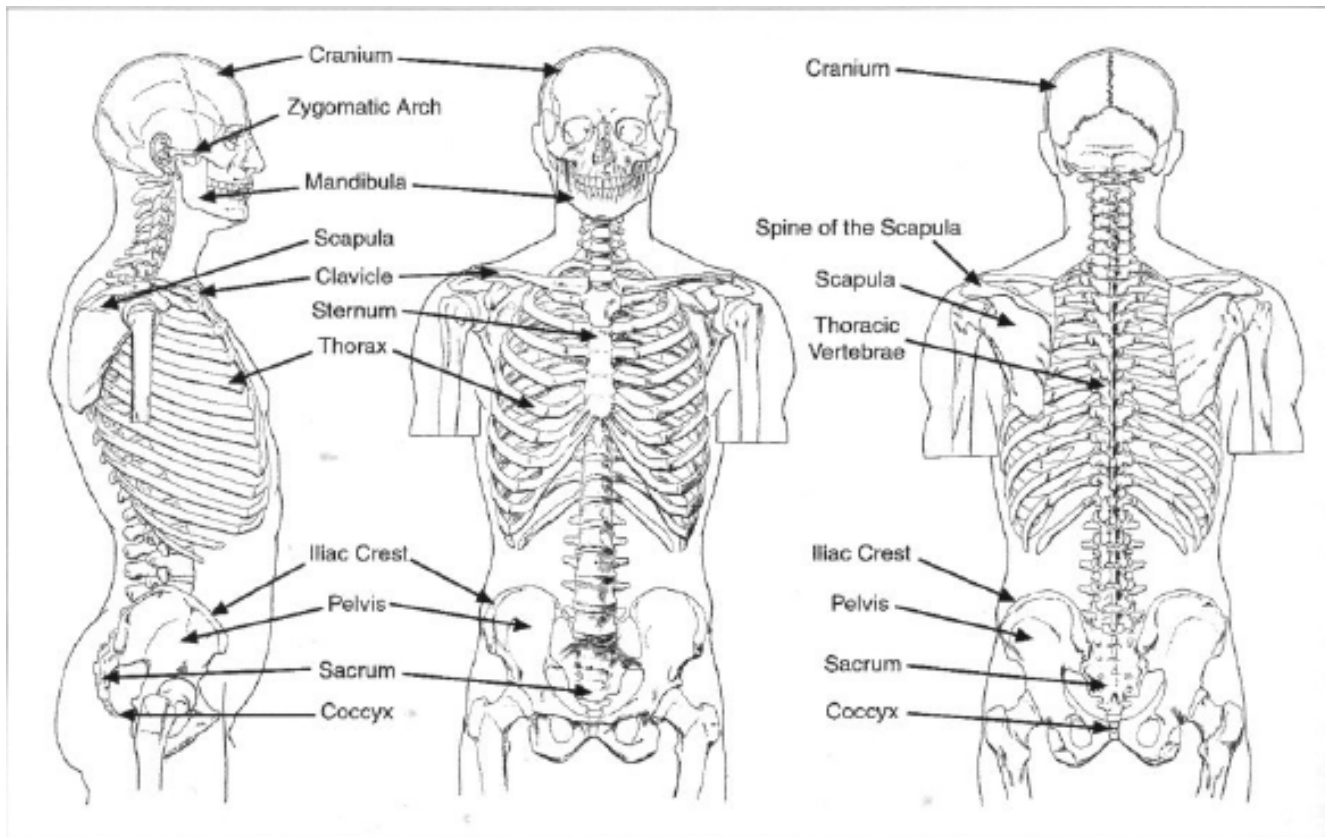

Movilidad de la columna vertebral



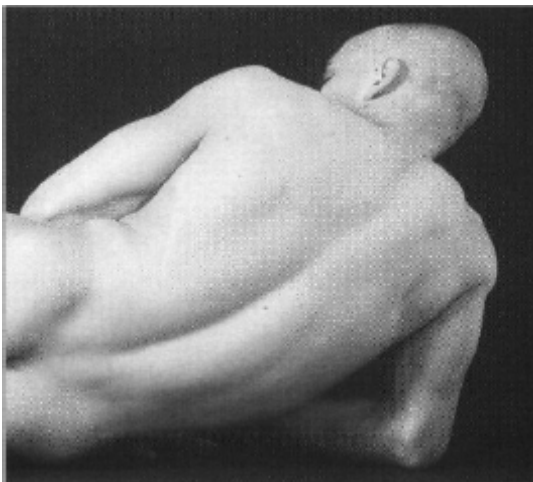

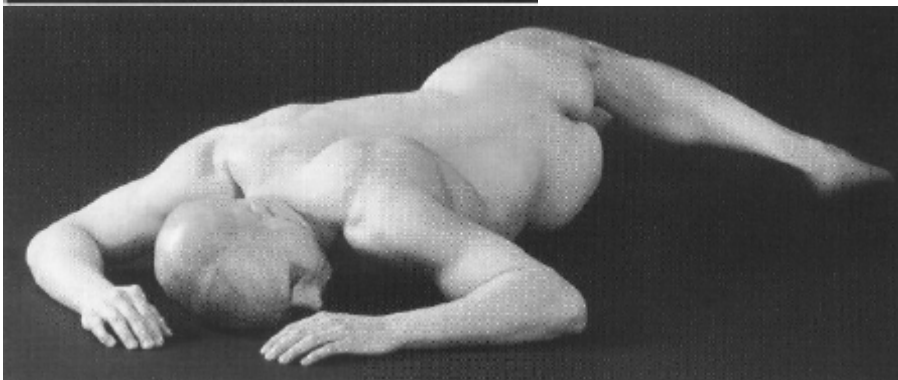

Arco Torácico



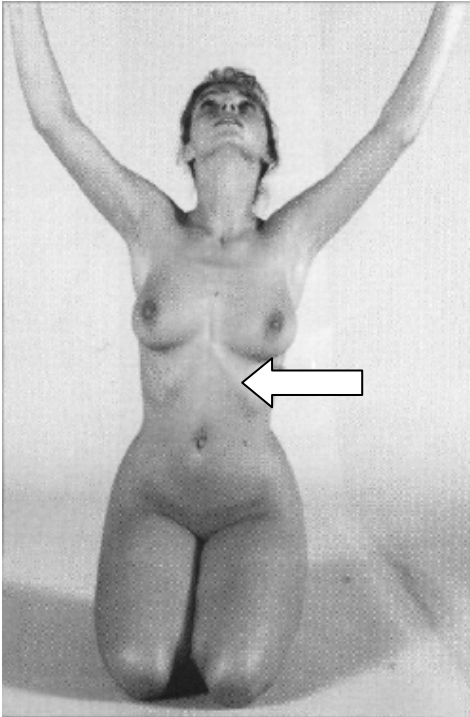

Cresta ilíaca de la pelvis



Cintura escapular (clavícula y omóplato)



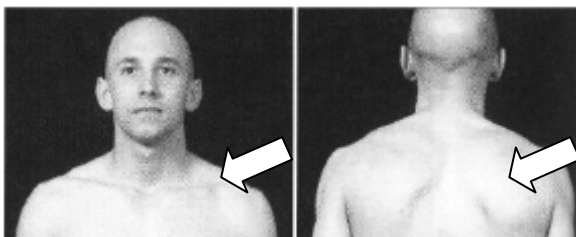

Huesos del Brazo



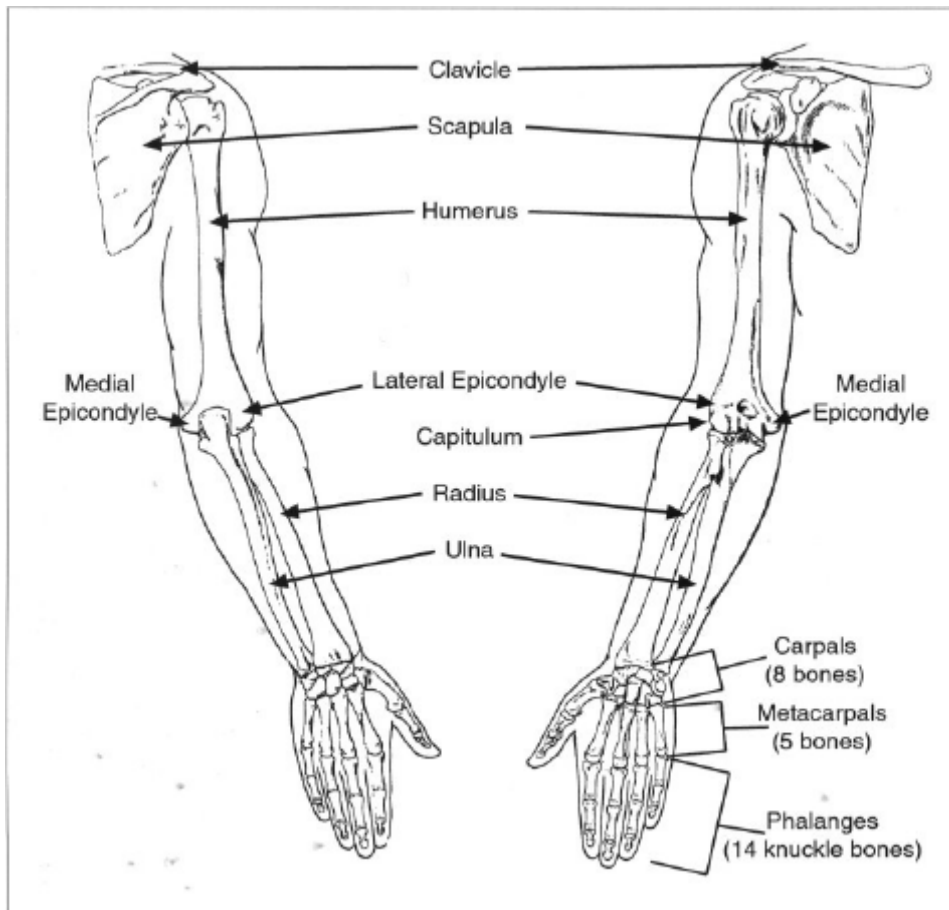

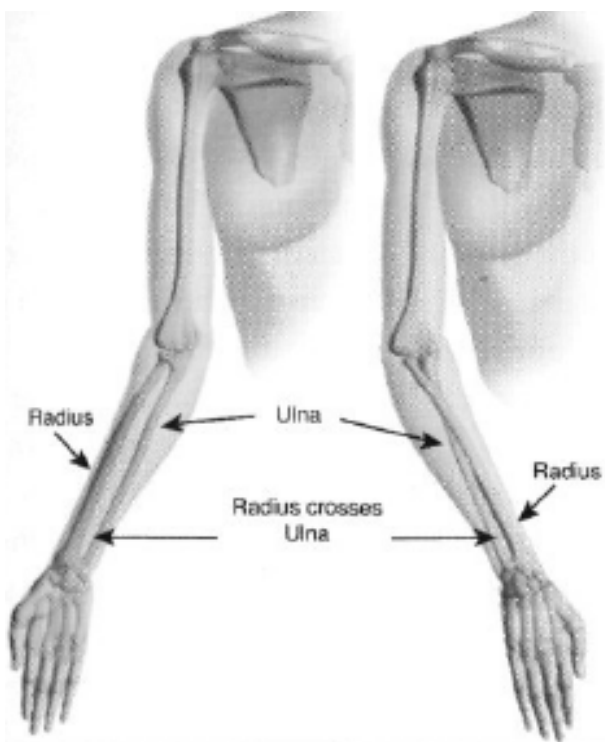

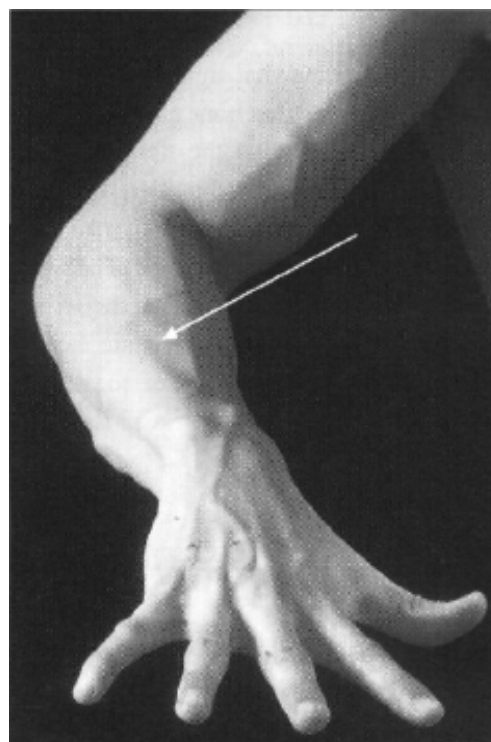

Huesos de la Pierna



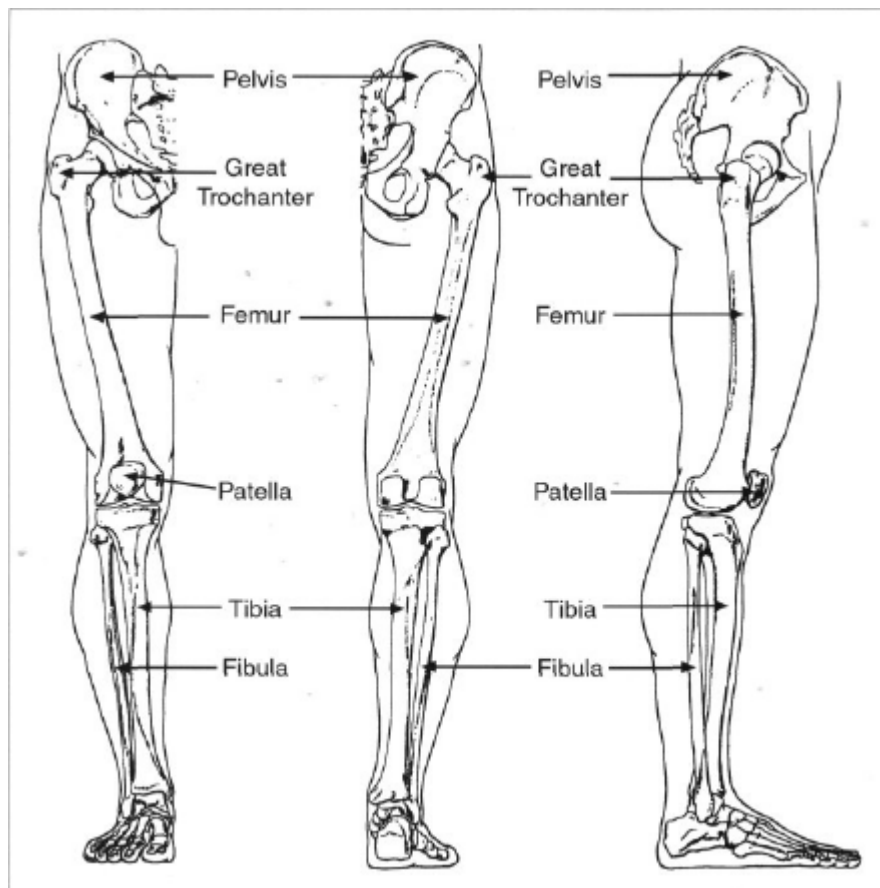

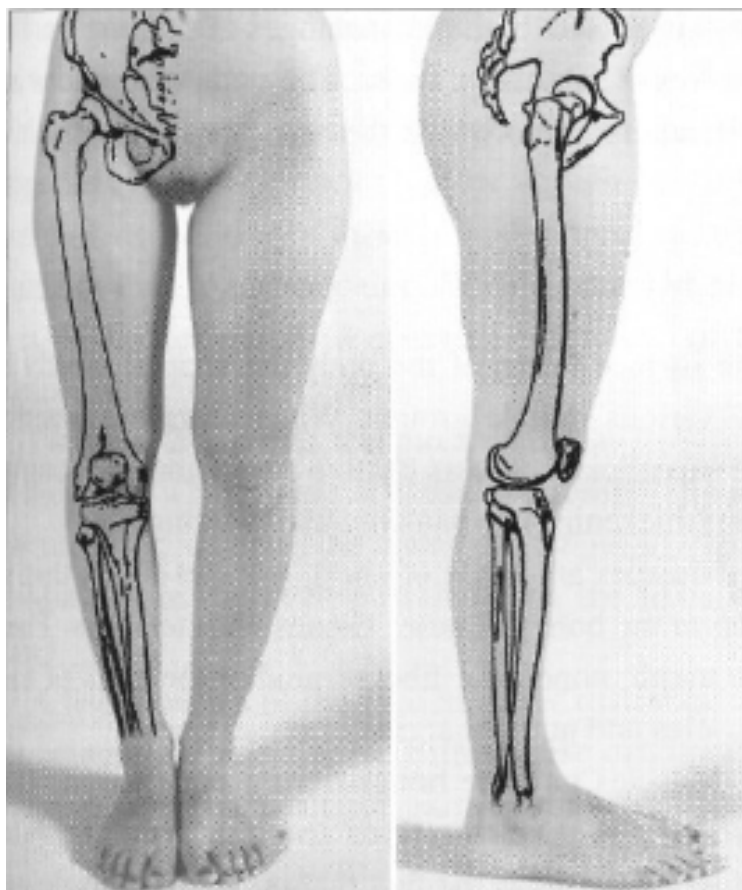

Esqueleto del Pie



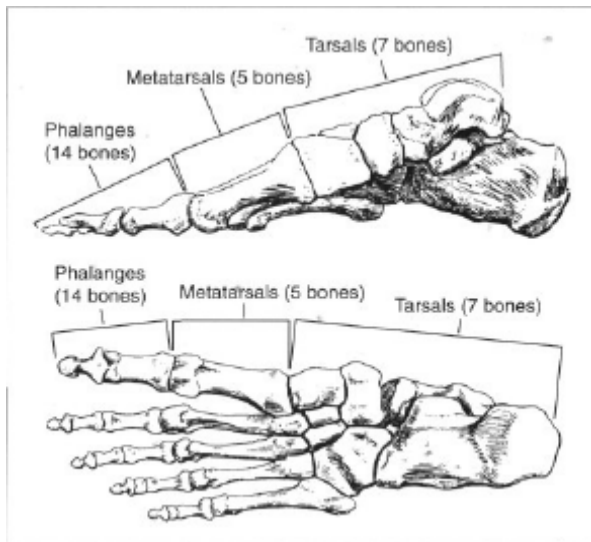

Tobillo interno mas alto que el externo



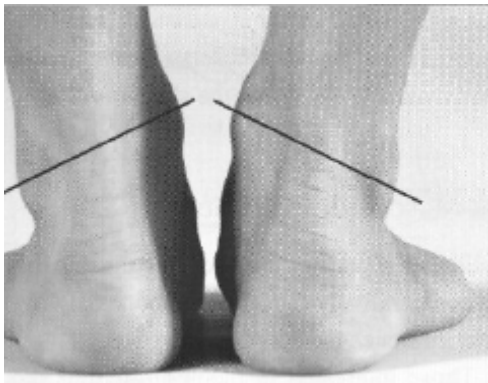

Los dos arcos del pie



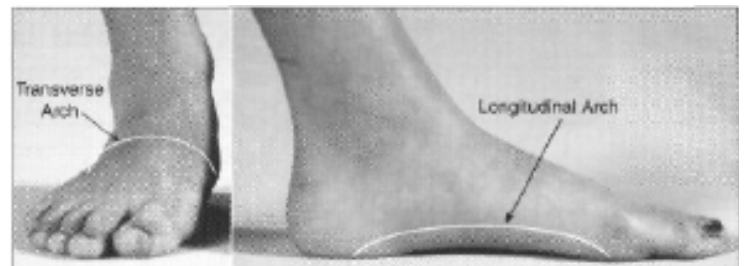

Los ligamentos



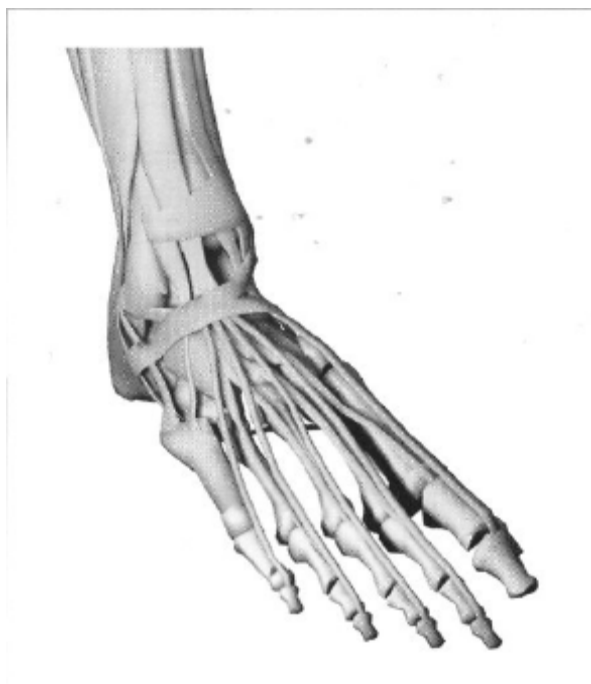

Músculos de la Cabeza



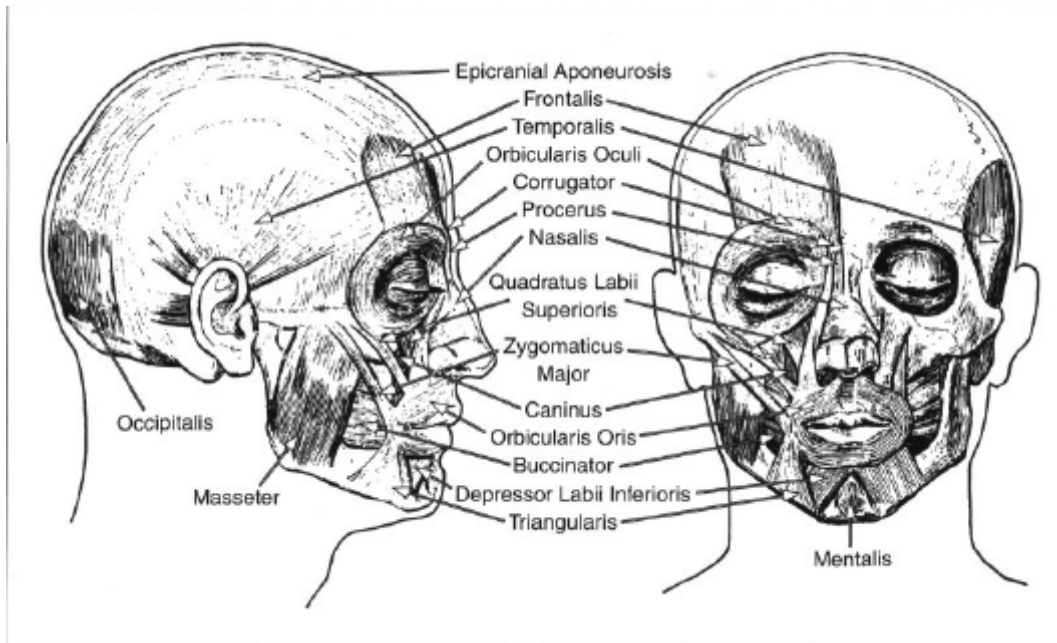

Músculos del Cuello

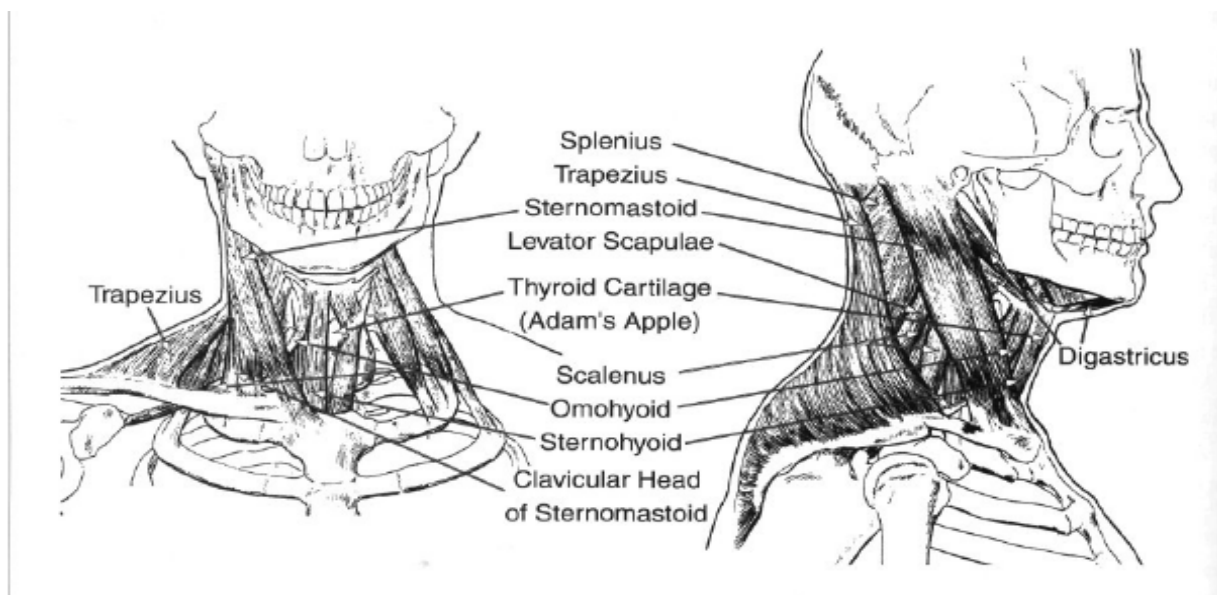

Los dos músculos mas prominentes del cuello (Trapezio y esternocleidomastoideo)

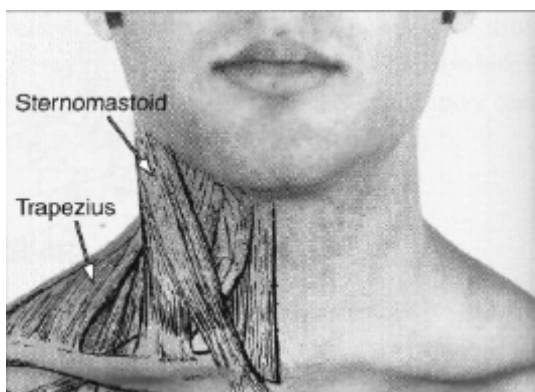

Los músculos del Torso





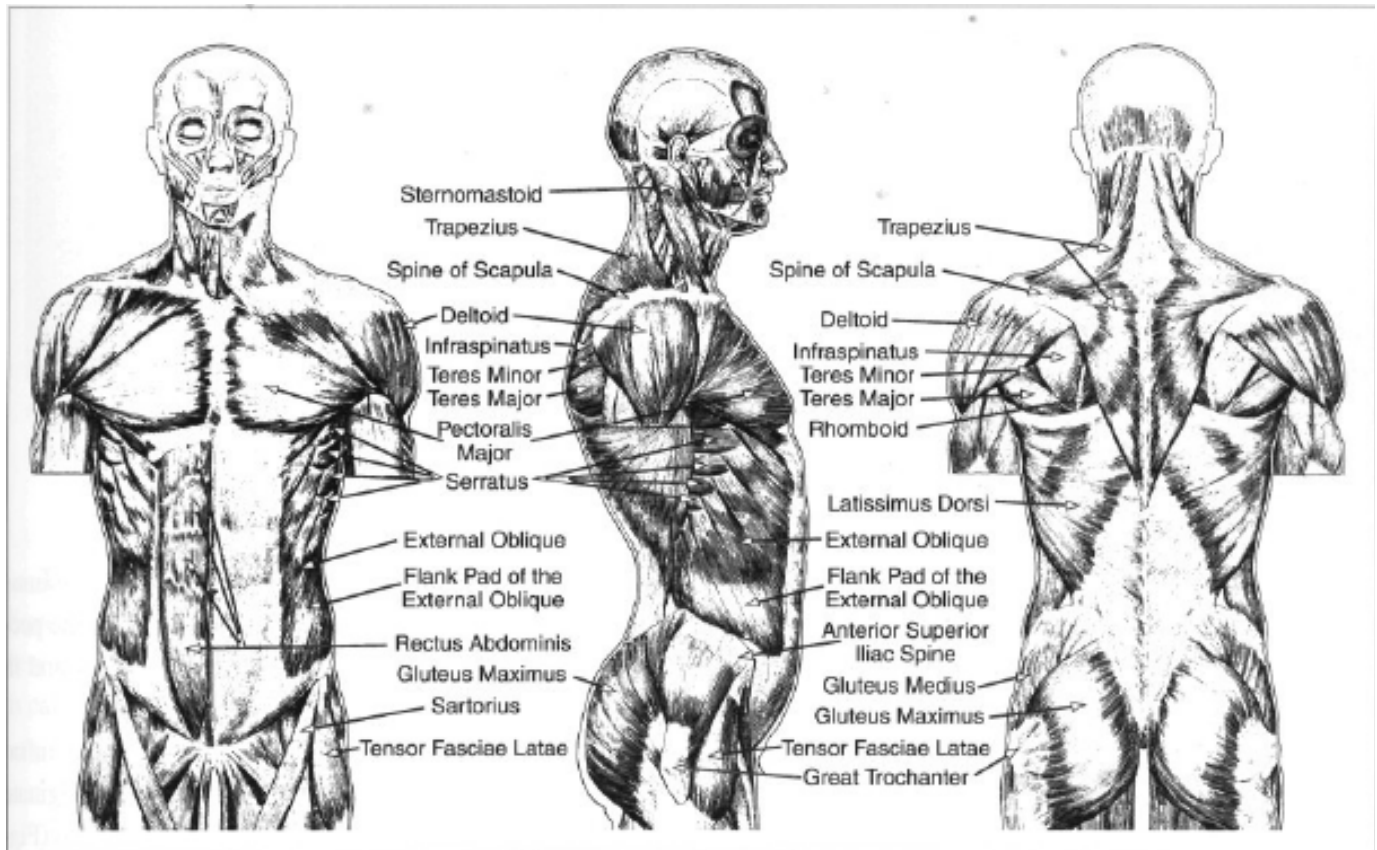

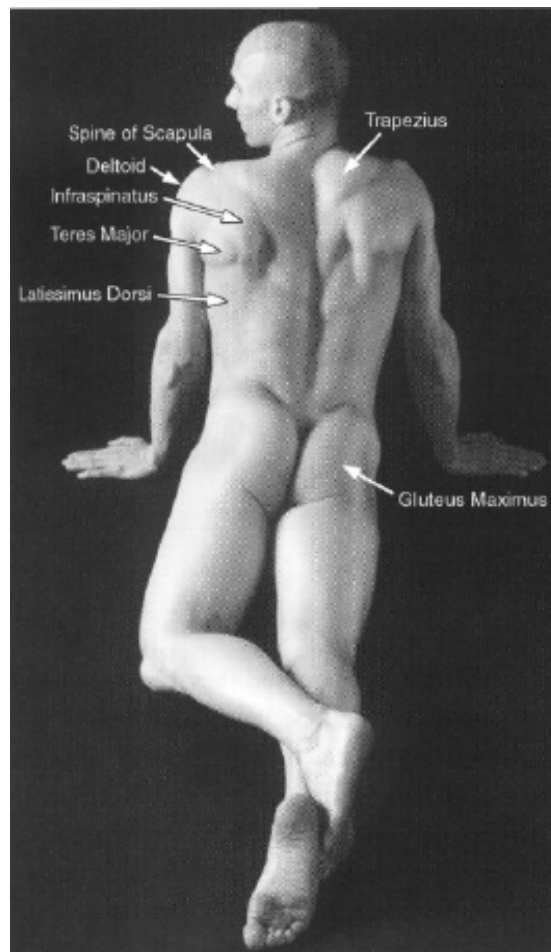

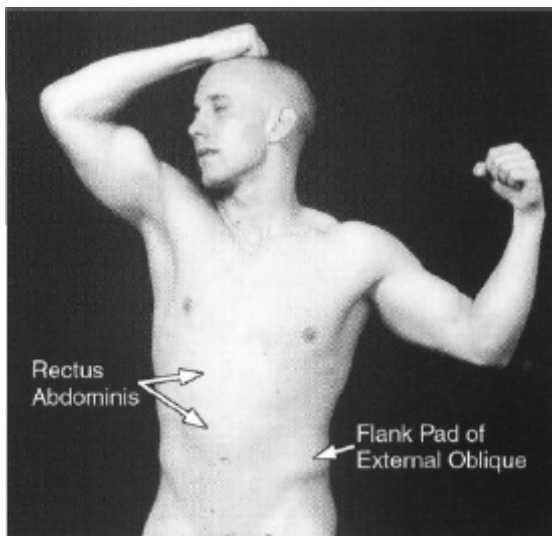

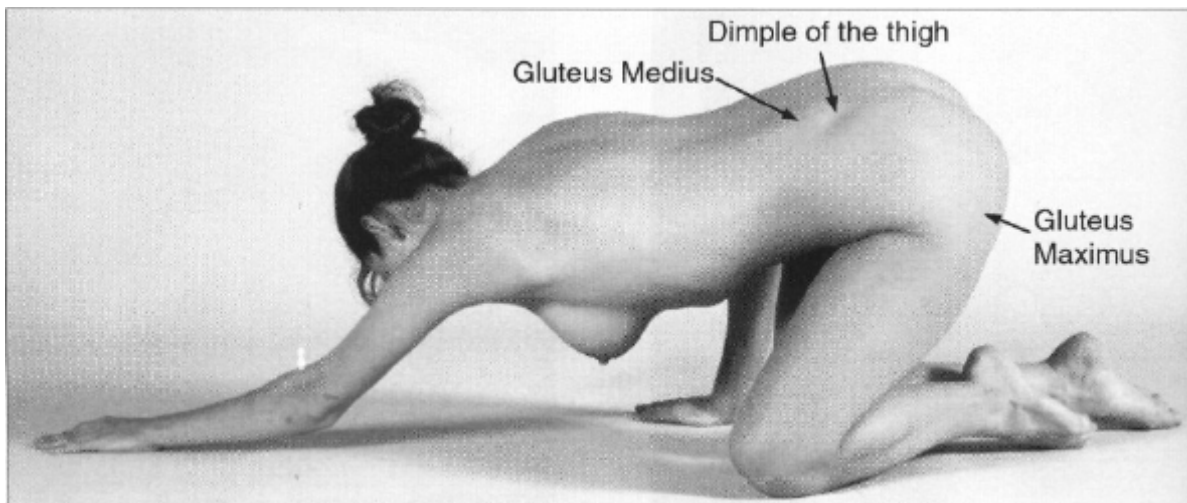

Músculos del Brazo



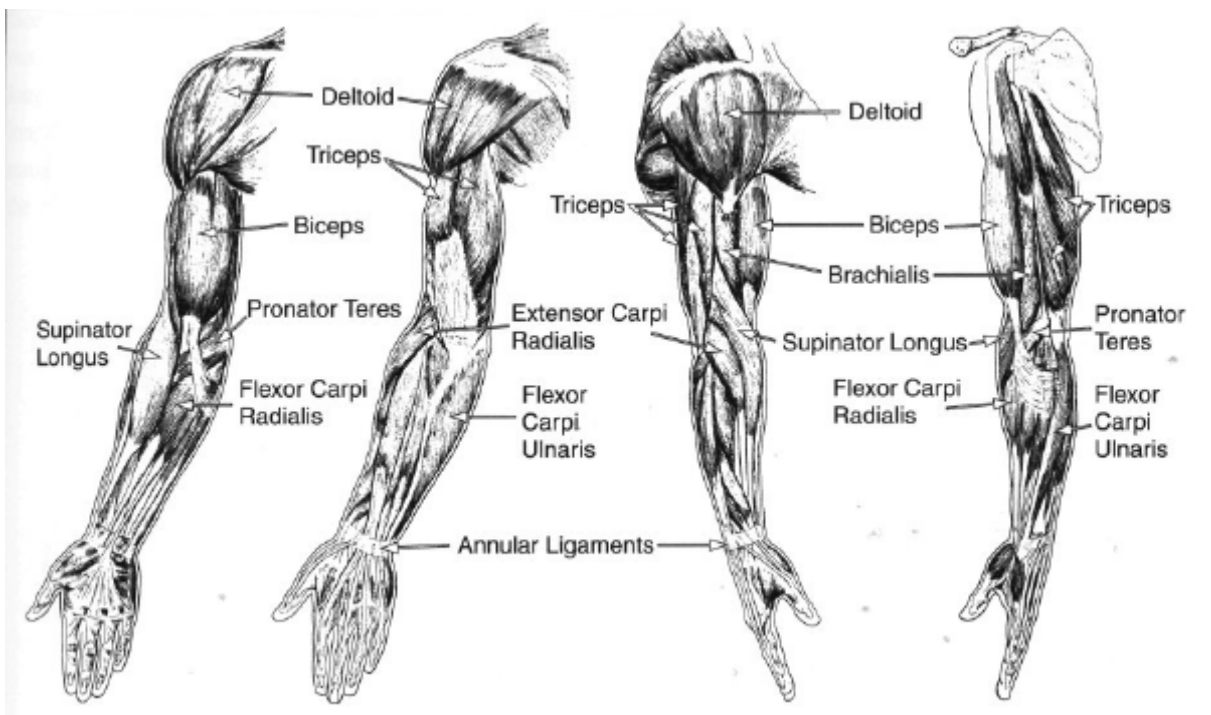

Músculos de la Pierna

